

# DR SHOUVIK SAHA

# CONSULTANT RADIOLOGIST BSC, MBBS, FRCR

#### GMC NO: 6143210

**Royal Wolverhampton NHS Trust** (2014 - Present) Nuffield Wolverhampton Hospital (2015 - Present) Harborne Hospital (2024 - Present)



## **EXPERT INFORMATION**

#### **SPECIALIST AREAS:**

 Musculoskeletal radiology

#### **CASES ACCEPTED:**

Claimant age: 12+

Clinical assessments

Remote assessments

Home visits

**Prison visits** 

**Criminal cases** 

**Screening reports** 

**Desktop reports** 

Family cases

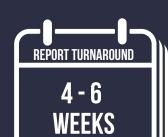



## **EXPERT RATIO**

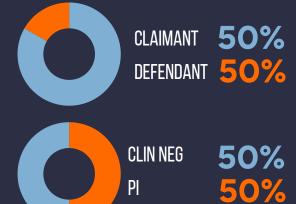

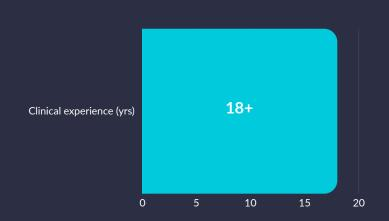

## **VENUES:**



### **FURTHER INFO:**

**Court experience Bond Solon trained** Legal aid (LAA) Personal Injury **Clinical Negligence:** 

- Causation
- Liability
- **Breach of Duty**
- **Condition & Prognosis**

#### CONTACT

enquiries@mlas.co.uk



www.mlas.co.uk 0114 245 5423

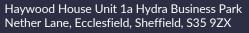





## DR SHOUVIK SAHA

**CONSULTANT RADIOLOGIST** BSC, MBBS, FRCR

### **CASES RELATING TO:**

- General radiology
- Musculoskeletal radiology
- Musculoskeletal ultrasound
- Acute and general CT imaging
- Trauma imaging
- Arthritis imaging
- Spinal imaging
- **Fractures**
- MRI
- CT
- Spinal injections
- Thoracic meningocele
- Ophthalmology
- Colorectal cancer
- Lupus
- Thyroid eye disease
- Occult giant cell arteritis (GCA)
- Uveitis
- Oral and Maxillofacial
- Imaging of the shoulder
- Aseptic lymphocyte-dominat vasculitis lesion (ALVAL)

- Metastatic squamous cell carcinoma (SCC)
- Epigastric pain
- X-ray
- MRI in orthopaedics
- Ultrasound
- Image guided injections
- Ultrasound suprascapular nerve
- Cerebral palsy
- Rheumatology
- Dyspnoea
- Pseudoaneurysm
- Posterior interosseous neuropathy (PIN)
- Impalpable parotid oncocytoma
- Skeletal radiology
- Paediatric chest radiographs
- Dacryocystorhinostomy surgery outcomes
- MSK hand and wrist injury
- Cytology
- Soft tissue injuries
- Sports injuries

### **MEDICO LEGAL EXPERIENCE:**

Dr Saha is a Consultant Radiologist with subspecialty expertise in Musculoskeletal Radiology. He provides specialist imaging services for arthritis, spinal disorders, and sports injuries and holds the position of Trust Lead for Spinal and Rheumatological Imaging within his NHS practice.

Dr Saha has completed the Cardiff University Bond Solon Expert Witness Certificate, having undertaken advanced training in both excellence in report writing and excellence in courtroom skills. This formal training underpins his commitment to delivering clear, objective, and legally robust expert reports.

He is regularly instructed by both Claimant and Defendant solicitors in clinical negligence and personal injury cases. Dr Saha is experienced in providing expert opinion on causation, condition and prognosis, breach of duty and liability.

#### CONTACT







www.mlas.co.uk

0114 245 5423



### **CLINICAL EXPERIENCE:**

Dr Saha is a Consultant Musculoskeletal Radiologist at the Royal Wolverhampton NHS Trust, where he has been serving since 2014. He specialises in advanced imaging techniques for diagnosing and treating a variety of musculoskeletal disorders, including conditions affecting the joints, muscles, tendons, nerves and spine.

Dr Saha graduated with distinction from Guy's, King's & St. Thomas' School of Medicine in 2006 and prior to that gained a First Class Honours degree in Radiological sciences from King's College London.

Dr Saha completed subspecialty fellowship training in Musculoskeletal Radiology at McGill University Health Centre in Canada. His training was further enriched by visiting fellowships at internationally renowned centres including the Royal National Orthopaedic Hospital, the Nuffield Orthopaedic Centre in Oxford, and Jikei University Hospital in Tokyo.

In his NHS role, Dr Saha serves as the Trust Lead for Spinal Imaging and Rheumatological Imaging, where he plays a key role in service development and the integration of advanced imaging techniques into clinical pathways. His practice focuses on high-resolution MRI and CT imaging for the assessment of complex musculoskeletal conditions, including inflammatory arthritis, degenerative spine disease, and soft tissue injuries.

### **PUBLICATIONS:**

Ndlovu S, Gaur B, Sureshkumar A, **Saha S**, Sidhu R. Isolated lateral thoracic meningocele. Cureus. Nov 5 2024. DOI: 10.7759/cureus.73041

Lawley A, **Saha S**, Manfredonia F. Posterior Interosseous Neuropathy: The diagnostic benefits of a multimodal approach to investigation. Clinical Case Reports March 2016. DOI: 10.1002/ccr3.544

**Saha S**, EM Graham. Non-steroidal anti-inflammatory drugs in the management of inflammatory eye disease. In: Zierhut M (2015) Intraocular Inflammation, 1st edition. Springer Berlin Heidelburg

Desai A, **Saha S**, Sharma N, Huckerby L, Houghton R. The short and medium-term effectiveness of CT-guided selective cervical nerve root injection for pain and disability. Skeletal Radiology DOI 10.1007/s00256-014-1843-4

**Saha, S.**, Burke, C., Desai, A., Vijayanathan, S., & Gnanasegaran, G. (2013). SPECT-CT: Applications in musculoskeletal radiology. The British Journal of Radiology, 86(1031)

Mandegaran R, **Saha S**, Desai A. Chronic localised lumbar pain in a 24 year old male. BMJ 2013;346:f2817

Duggan, P. J., Burke, C. J., Saha, S., Moonim, M., George, M., Desai, A., & Houghton, R. (2013). Current literature and imaging techniques of aseptic lymphocyte-dominated vasculitis-associated lesions (ALVAL). Clinical radiology, 68(11), 1089-1096















Burke C, Shah D, **Saha S** and Houghton R. Spondylolisthesis: A pictorial review. British Journal of Hospital Medicine. 73;12; 11th December, 2012. PP 691-695

Ultrasound guided wire localisation to aid surgical biopsy of impalpable parotid oncocytoma. Woodhouse NR, Williams MD, **Saha S**, Howlett DC. International Journal Oral Maxillofacial Surgery. 2010 Nov 20. PMID: 21095102

Ultrasound guided core biopsy, fine needle aspiration cytology and surgical excision biopsy in the diagnosis of metastatic squamous cell carcinoma in the head and neck: An eleven year experience. **Saha S**, Woodhouse NR, Gok G, Ramesar K, Moody A, Howlett DC. European Journal of Radiology. 2010 Nov 17. PMID: 21093189

A rare cause of a parotid mass: spontaneous pseudoaneurysm of the superficial temporal artery. Woodhouse NR, Gok G, **Saha S**, Howlett DC. International Journal Oral Maxillofacial Surgery. 2010 Jul 6. PMID: 20615665

**Saha S**, Basu N, Howlett DC. A 58 year old man with epigastric pain and mass. British Medical Journal. 2010;340:c1908 Published 21 April 2010, doi:10.1136/bmj.c1908

Nanavaty MA, Spalton DJ, Boyce J, **Saha S**, Marshall J. Wavefront aberrations, depth of focus, and contrast sensitivity with aspheric and spherical intraocular lenses: Fellow-eye study. Journal of Cataract and Refractive Surgery. 2009;35(4):663-671

Husain R, Graham EM, Thomas D, **Saha S**, Plant G, Stanford M. Ocular Ischaemic Syndrome secondary to Occult Giant Cell Arteritis. Neuro-Ophthalmology. 2008;32(6):295-298

Germain S, **Saha S**, Gilbert J, Husain R, Nelson-Piercy C, Stanford M, Carroll P. Severe sight-threatening thyroid eye disease presenting de novo in a euthyroid pregnant woman. Endocrine Abstracts 2008;15:393

**Saha S**, EM Graham. Masquerade Syndromes – A question of awareness. In: Pleyer U, Forrester JV (2008) Uveitis and immunological disorders, 3rd edition. Springer Berlin Heidelburg.

Nicholson AG, Anderson E, **Saha S**, Indrajith M, Conrey B, Hughes J. Progressive dyspnoea, pleural effusions and lytic bone lesions. Thorax 2008;63(6):492,554

**Saha S**, Powell J, Tharakaram S. Terbinafine therapy and SCLE. The General Practitioner. 12th October, 2007

Saha S. IMG policy is not racist. BMA news. June 3, 2006



